

Pramod DEVKOTA, Shiraz AHMAD



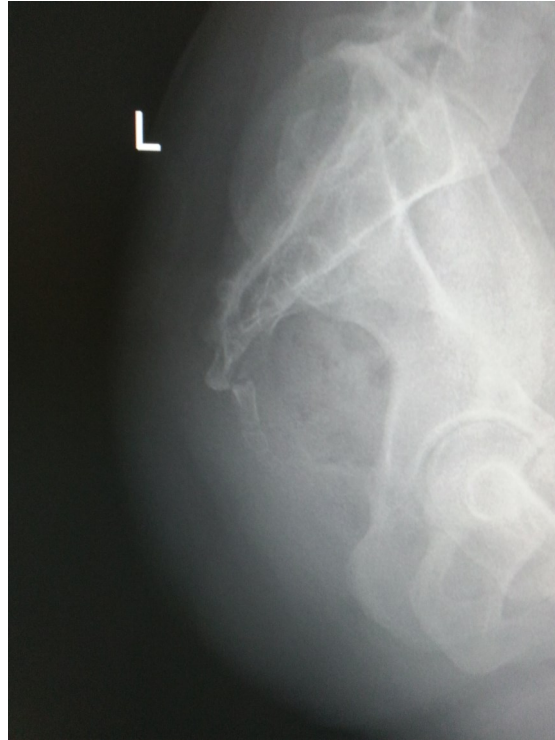

Figure 1

A 39-year-old lady presented to accident and emergency department with pain in her buttock and anal region following an accidental fall. She landed on her buttock in a sitting position while skating three days before. She started experiencing pain in her nether region after the fall and took some simple analgesics for the pain. But the pain intensity increased while driving and sitting which led her to seek medical advice. A sacral xray was taken (Figure 1).

What is the diagnosis?

Answer: refer to page 110

Correspondence author: Pramod DEVKOTA,
Department of Orthopaedics and Trauma Surgery, Suri Seri
Begawan Hospital, Kuala Belait, Brunei Darussalam.
email: pramodcd@yahoo.com
Tel: +673-3335331 ext 4076