

Shaifuzain AB-RAHMAN and Mohd Imran YUSOF



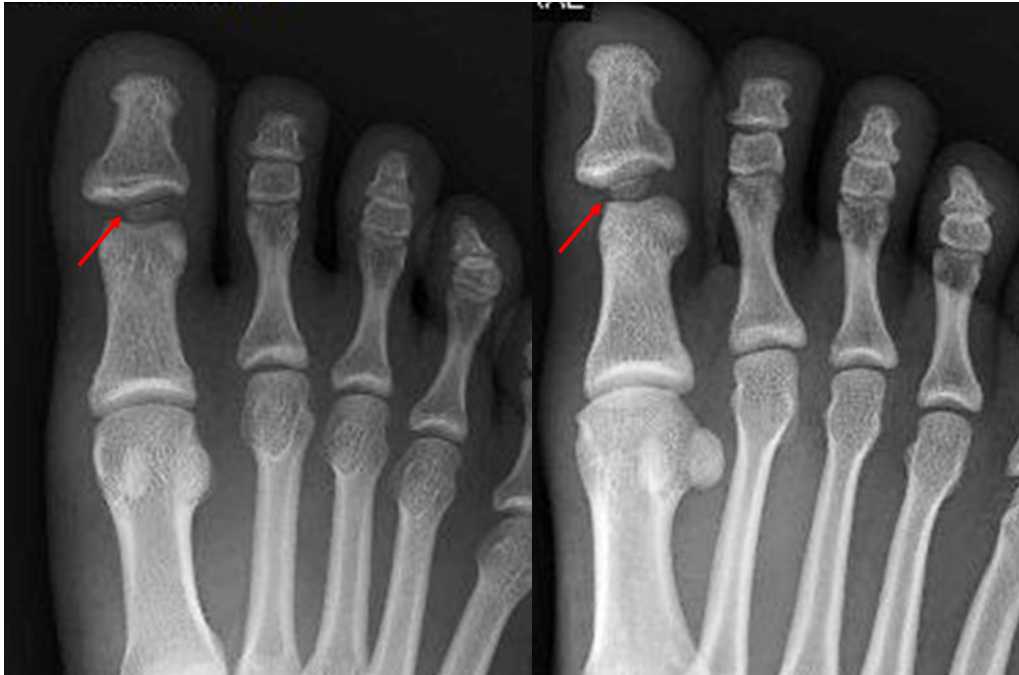

A 19-year-old man was seen at the orthopedic outpatient clinic for painful right big toe, 8 days after a motor vehicle accident (MVA). The pain and swelling of the right big toe has not improved since the MVA causing the patient to seek further treatment. Clinical assessment showed swollen right big toe which was tender to touch. There was no significant deformity noted. Review of plain radiograph of the right foot is diagnostic.

What is diagnosis?

Answer: refer to page 42

Correspondence author: Dr Shaifuzain Ab-Rahman
Department of Orthopaedic and Traumatology, School of Medicine, Hospital Universiti Sains Malaysia, 16150 Kubang Kerian, Kelantan, MALAYSIA
Ph (Office): +6097676398
Fax (Office): +6097676389
Email: shaifuzain@usm.my or shaifu69@yahoo.com