

**Zainal Adwin ZAINAL ABIDIN**



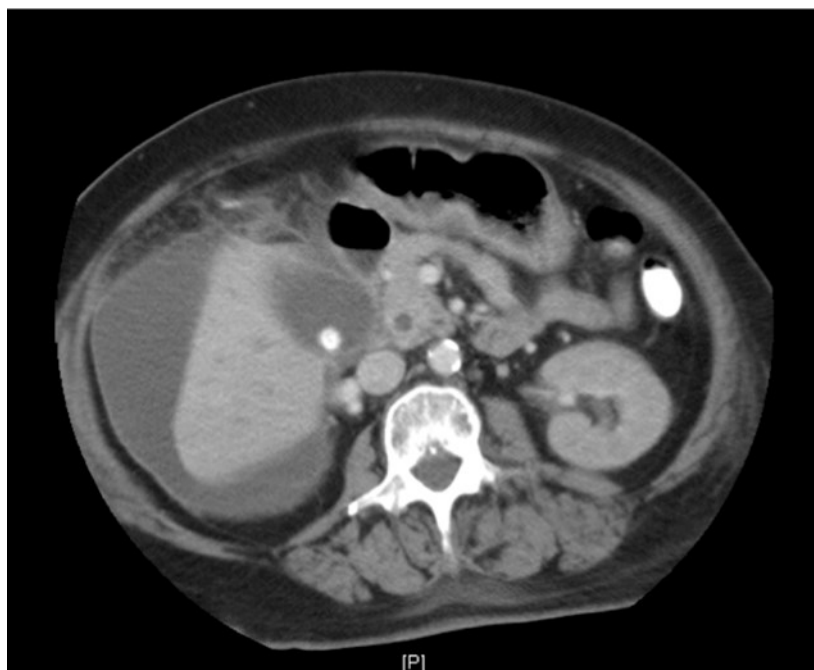

A 65-year-old lady presented with a 3-day history of high-grade fever, right hypochondrium pain and jaundice. Clinically she was septic and biochemically it showed features of biliary obstruction. A computed tomography scan of the abdomen was performed.

**What is the diagnosis?**

**Answer:** refer to page 41

**Correspondence author:** Zainal Adwin Zainal Abidin  
Department of General Surgery, Surgical Sciences Cluster,  
Faculty of Medicine, Universiti Teknologi MARA, Malaysia.  
(e-mail: zainaladwin@gmail.com)

---