

Vui Heng CHONG



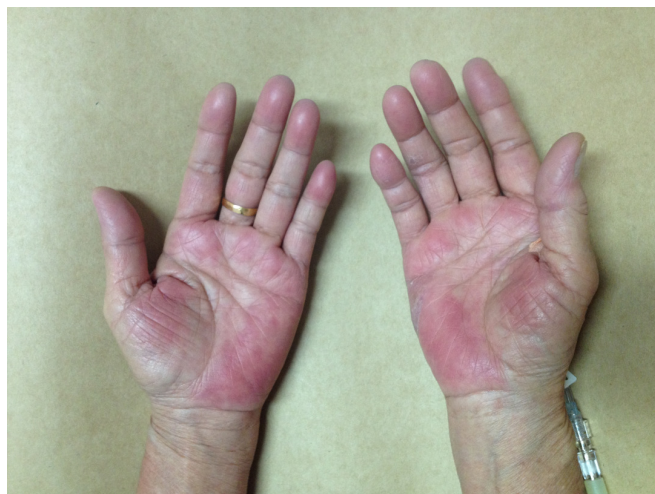

This 55-year-old lady presented with increasing lethargy, abdominal distension and leg oedema. She had a history of blood transfusion thirty year ago when she after delivering her first child through caesarean section. Examination revealed several abnormalities, one of which is shown (**Panel**).

What is the diagnosis?

Answer: refer to page 121

Correspondence author: Vui Heng CHONG
Department of Medicine,
RIPAS Hospital, Bandar Seri Begawan BA 1710,
Brunei Darussalam.
Tel: +673 2242424 Ext 5233
E mail: chongvuih@yahoo.co.uk