

Kui Chuan TING and Vui Heng CHONG



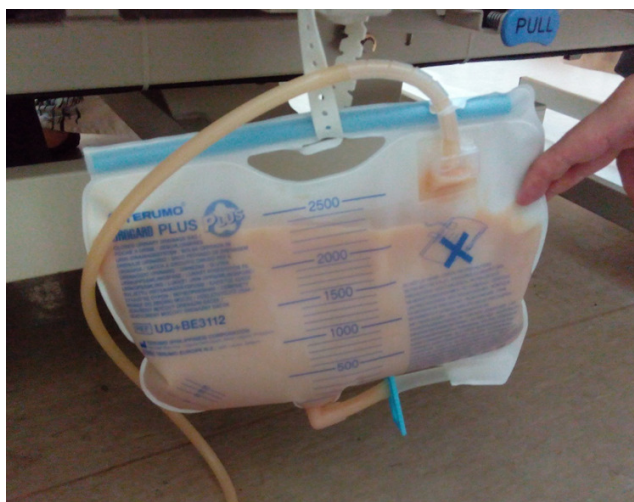

A elderly lady with a background history of advanced ovarian tumour was admitted with recurrent abdominal distension. She previously had had paracentesis to relieve her symptoms. On this occasion, she noted that the effluent (**Panel**) was different from previous drainage.

What is the diagnosis?

Answer: refer to page 62

Correspondence author: Vui Heng CHONG
Department of Medicine, RIPAS Hospital,
Bandar Seri Begawan BA 1710, Brunei Darussalam.
Tel: +673 2242424 Ext 5233
E mail: chongvuih@yahoo.co.uk