

Amal YAKUB and Vui Heng CHONG



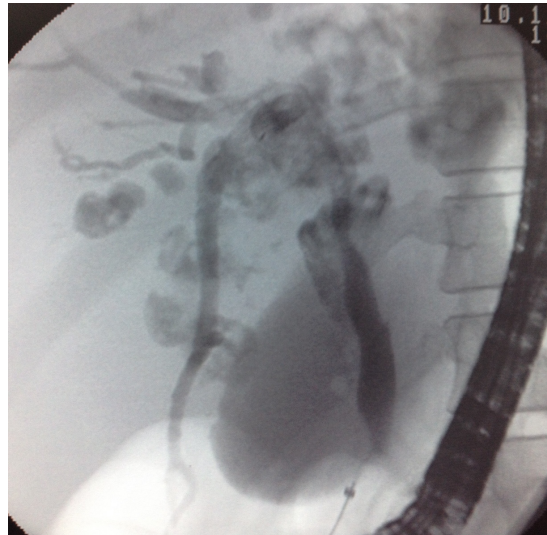

A young man was admitted with recurrent right abdominal pain, fever and jaundice. The image (**Panel**) was taken from an Endoscopic Retrograde Cholangiography (ERC).

Q: What is the diagnosis?

Answer: refer to page 279

Correspondence author: Vui Heng CHONG
Division of Gastroenterology and Hepatology,
Department of Medicine, RIPAS Hospital, Bandar
Seri Begawan BA 1710, Brunei Darussalam.
Tel: +673 2242424 Ext 5233
E mail: chongvuih@yahoo.co.uk