

Chee Fui CHONG



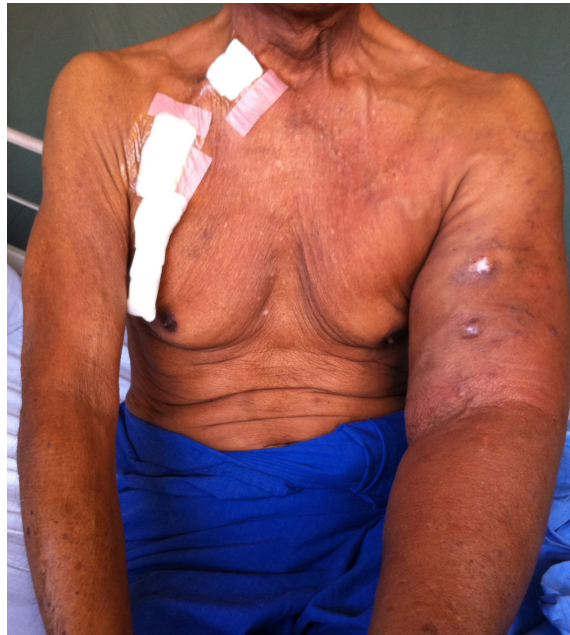

A 74-year-old Malay man presented with a two-month history of progressive swelling of left arm (**Panel**). He suffers from diabetes mellitus, hypertension, hyperlipidemia and end stage renal failure for which he undergoes regular haemodialysis three times a week. He has had multiple changes of the dialysis catheter.

What is the diagnosis?

Answer: refer to page 161

Correspondence author: Chee Fui CHONG,
Department of Surgery,
RIPAS Hospital, Bandar Seri Begawan BA 1710,
Brunei Darussalam.
Tel: +673 2242424 Ext 6280
E mail: wcfchong@gmail.com