

Pei Yee ONN and Vui Heng CHONG



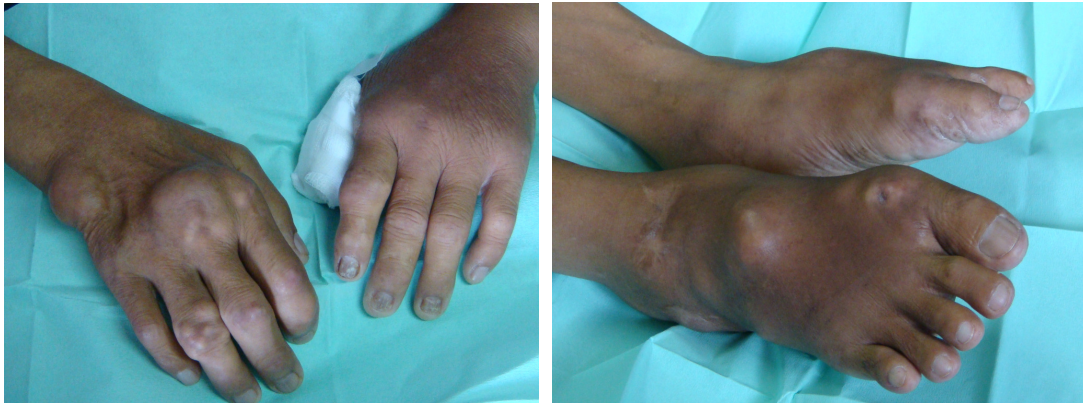

This middle aged gentlemen presented with recurrent episodes of joints pain (**Panels**). Among some of the episodes, he had also noticed discharge of whitish materials from the swellings. He also has swellings in the elbows, earlobes and the Achilles tendons.

What is the diagnosis?

Answer: refer to page 160

Correspondence author: Vui Heng CHONG
Department of Medicine,
RIPAS Hospital, Bandar Seri Begawan BA 1710,
Brunei Darussalam.
Tel: +673 2242424 Ext 5233 Fax: +673 2242690
E mail: chongvuih@yahoo.co.uk