

**Paisal HUSSIN, Siti Munira Seri MASRAN, Maliza MAWARDI, Manohar ARUMUGAM**



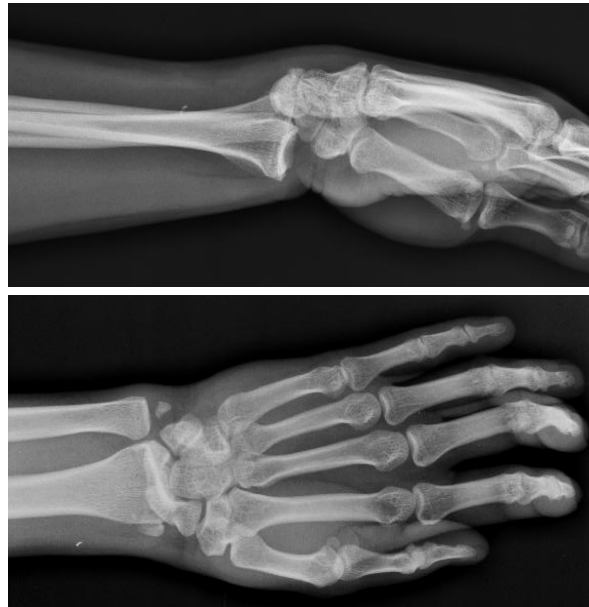

A 20-year-old motor vehicle accident victim was admitted to the orthopaedic ward with pain and swelling of his left arm. Physical examination revealed loss of normal wrist contour with prominence on the dorsal aspect of his wrist along with sensory deficit in the median nerve distribution. A radiograph was taken and is shown (**Panels**).

**What is the diagnosis?**

**Answer:** refer to page 110

**Correspondence author:** Paisal HUSSIN  
Department of Orthopaedic, Faculty of Medicine  
and Health Sciences, Universiti Putra Malaysia,  
43400, Serdang, Selangor, Malaysia  
E mail: paisalh@gmail.com