

Pei Yee ONN and Vui Heng CHONG



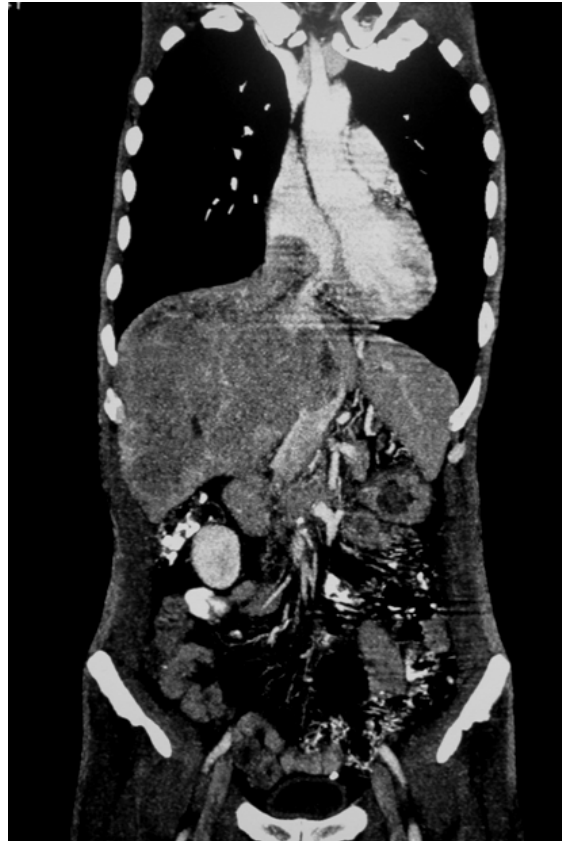

A 50-year-old man presented with increasing abdominal discomfort and upper abdominal fullness. He was previously diagnosed with chronic hepatitis B infection but in the last five year he had defaulted his follow-up. Ultrasound scan of the abdomen showed an abnormality and this was further evaluated with a computed tomography scan (**Panel** showing a reconstructed image).

What is the diagnosis?

Answer: refer to page 58

Correspondence author: Vui Heng CHONG,
Department of Medicine,
RIPAS Hospital, Bandar Seri Begawan BA 1710,
Brunei Darussalam.
Tel: +673 2242424 Ext 5233
E mail: chongvuih@yahoo.co.uk