

Nurulummi ADNAN and Vui Heng CHONG



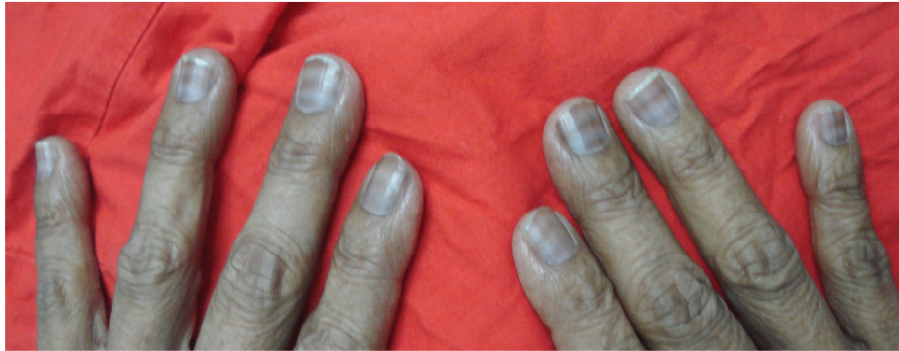

An elderly lady with background history of bronchogenic carcinoma undergoing chemotherapy was admitted with feeling lethargy and nonspecific weakness. She also had reduced appetite and oral intake for the past few months. Examination of her hands showed an abnormality as shown in the **Panel** above.

What is the diagnosis?

Answer: refer to page 353

Correspondence author: Vui Heng CHONG
Department of Medicine, RIPAS Hospital,
Bandar Seri Begawan BA 1710, Brunei Darussalam.
Tel: + 673 2242424 Ext 5233
Fax: +673 2242690
E mail: chongvuih@yahoo.co.uk