

Kai Shing KOH and Vui Heng CHONG



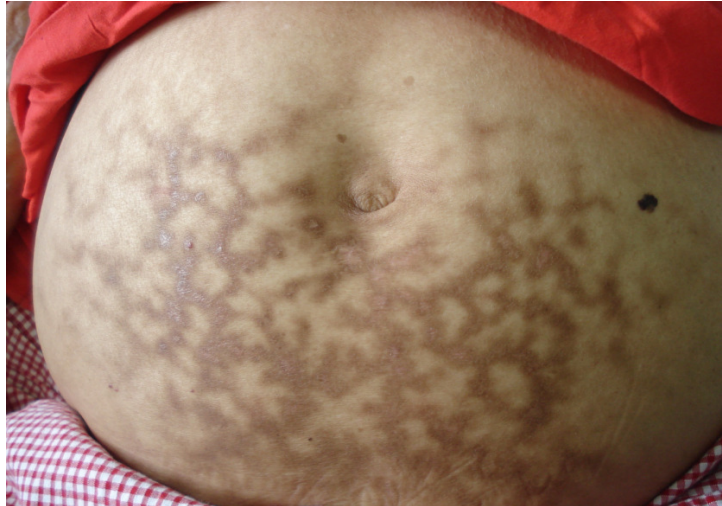

A Malay lady in her fifties presented with chronic abdominal pain and constipation. She previously had been evaluated with upper and lower gastrointestinal endoscopies, ultrasound and computed tomography scan of the abdomen which did not reveal any abnormal findings. Examination of her abdomen revealed this pigmented cutaneous changes (**Panel**).

What is the diagnosis?

Answer: refer to page 351

Correspondence author: Vui Heng CHONG
Department of Medicine, RIPAS Hospital,
Bandar Seri Begawan BA 1710,
Brunei Darussalam.
Tel: + 673 2242424 Ext 5233
E mail: chongvuih@yahoo.co.uk