

Ian BICKLE



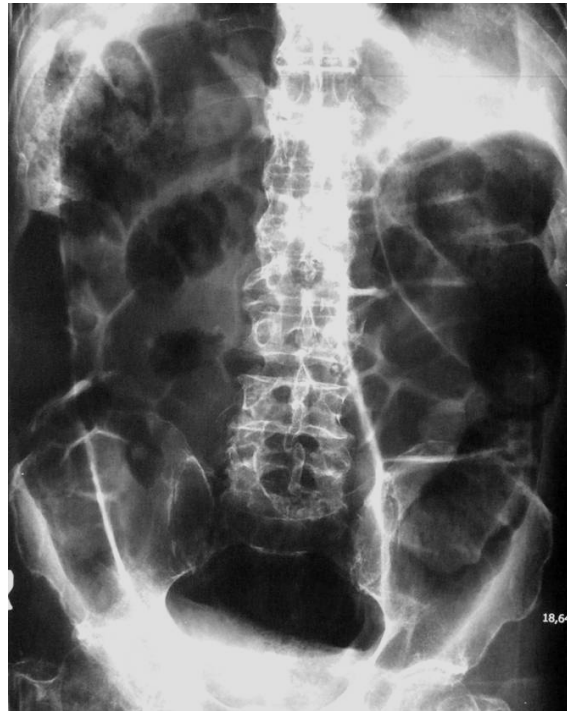

An 82-year-old man presented to the Accident and Emergency department with abdominal pain and distension. He had attended previously to the surgical team with similar problems. Plain abdominal radiography is shown above (**Panel**).

What is the diagnosis?

Answer: refer to page 188

Correspondence author: Ian C BICKLE
The Department of Radiology
RIPAS Hospital, Bandar Seri Begawan BA 1710,
Brunei Darussalam.
Tel: +673 2242424 Ext 6304
E mail: ian@bickle.co.uk