

Ian BICKLE



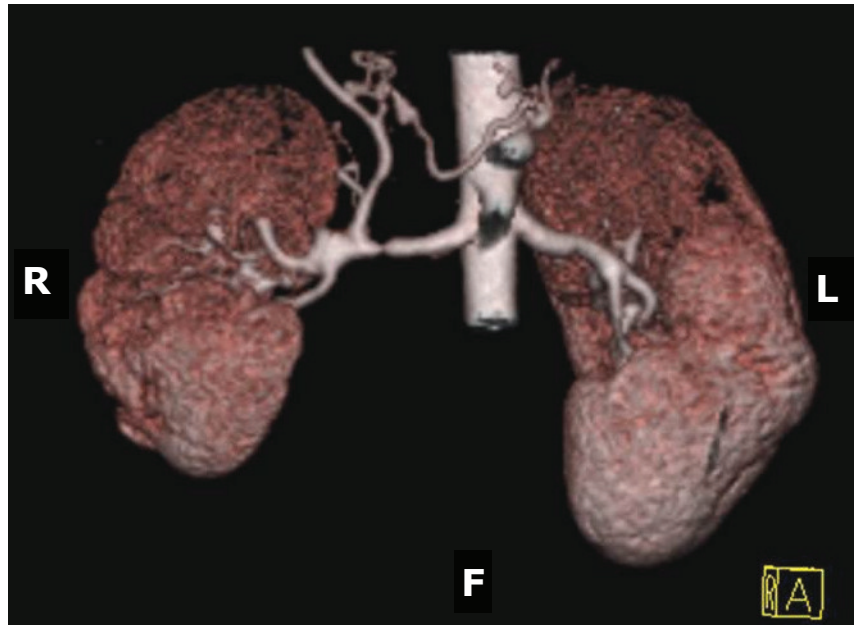

A 24-year-old female with a normal body mass index was undergoing investigation for refractory hypertension. Ultrasound imaging identified a disparity in bipolar renal lengths and a subsequent renal artery Doppler suggested a velocity change in the right renal artery. Computed tomographic angiography (CTA) of the kidneys (**Panel**) was performed for further assessment.

What is the diagnosis?

Answer: refer to page 104

Correspondence author: Ian C BICKLE
The Department of Radiology
RIPAS Hospital, Bandar Seri Begawan BA 1710,
Brunei Darussalam.
Tel: +673 2242424 Ext 6304
E mail: ian@bickle.co.uk